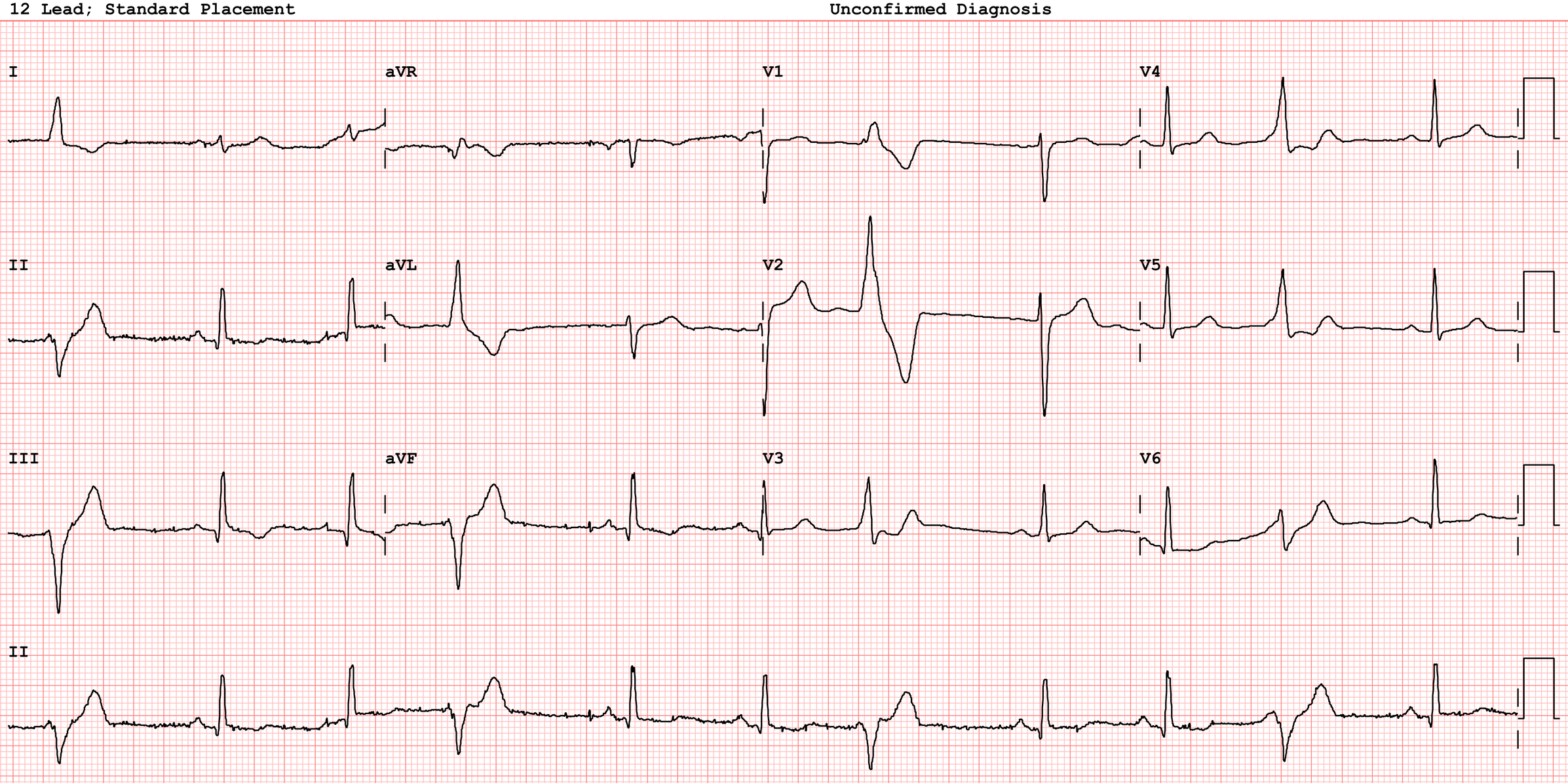
ABBOJU SHANKARAIAH 15/12/2024 11:02:40

57 Years Male SRINIVASA HEART CENTRE,HNK,WGL.

Rate	61	. SINUS RHYTHM.....normal P axis, V-rate 50- 99
RR	984	. VENTRICULAR TRIGEMINY.....trigeminy string>6 w/ V complexes
PR	166	. INFERIOR INFARCT, AGE INDETERMINATE.....Q>35mS, T neg, II III aVF
QRSD	93	. BASELINE WANDER IN LEAD(S) V2,V5
QT	430	
QTcB	433	
QTcF	432	
--AXIS--		
P	67	
QRS	89	
T	-17	

- ABNORMAL ECG -

12 Lead; Standard Placement Unconfirmed Diagnosis



Device: Speed: 25 mm/sec Limb: 10 mm/mV Chest: 10.0 mm/mV F 60~ 0.15-150 Hz 100B CL P?